Revised: 2 April 2019

ORIGINAL ARTICLE

The clinical characteristics of coronary artery fistula anomalies in children and adults: A 24-year experience

Kieu T. Huynh MD¹ Vien T. Truong MD^{2,3} Tam N. M. Ngo MD^{3,4} Thao B. Dang MD⁵ Wojciech Mazur MD^3 | Eugene S. Chung $MD^{3,6}$ | Justin T. Tretter MD^7 | Dean J. Kereiakes MD^3 | Tuven K. Le MD^8 | Vinh N. Pham MD^1

¹Department of Cardiology, Tam Duc Heart Hospital, Ho Chi Minh City, Vietnam

²Department of Cardiology, The Sue and Bill Butler Research Fellow, The Linder Research Center, Cincinnati, Ohio, USA

³Department of Cardiology, The Christ Hospital Health Network and The Lindner Research Center, Cincinnati, Ohio, USA

⁴Department of Cardiology, Pham Ngoc Thach University of Medicine, Ho Chi Minh City, Vietnam

⁵Department of Cardiology, Tan Tao University School of Medicine, Tan Duc Ecity, Long An, Vietnam

⁶Department of Cardiology, The Margo and Frank Homan Family Foundation Endowed Chair in Heart Failure

⁷Department of Cardiology, Heart Institute, Cincinnati Children's Hospital Medical Center, Cincinnati, Ohio, USA

⁸Department of Cardiology, Heart Institute of Ho Chi Minh City, Ho Chi Minh City, Vietnam

Correspondence

Kieu T. Huynh, Tam Duc Heart Hospital, 4 Nguyen Luong Bang, District 7, Ho Chi Minh City, Vietnam. Email: tkieu1224@gmail.com

Abstract

Objectives: The aim of our work is to investigate the clinical characteristics of coronary artery fistula (CAF) anomalies in South Vietnam.

Methods: This is a retrospective analysis of 119 patients with diagnosis of definite CAF between January 1992 and April 2016. The demographic, clinical, echocardiographic, and angiographic characteristics and management of CAF with short-term outcomes are described.

Results: The median age was 15 years (range, 1-79 years), with 49 male (41%) and 70 female (59%). There were 77 symptomatic patients (64.7%) and 91 patients (76.5%) who presented with a murmur. The electrocardiogram was abnormal in 45.4% and cardiac enlargement or increased pulmonary vasculature were seen in 76 patients (63.9%) on chest X-ray. The sensitivity of echocardiography for CAF diagnosis was 79%. The source of the fistula was most often from the RCA (54%), most commonly to right atrium (34.5%) or right ventricle (31.1%). In comparison with surgery, transcatheter closure had a shorter hospital length of stay (5.4 \pm 3.8 days vs 12.6 \pm 6.5 days, P = .02) and better postprocedural left ventricular ejection fraction (67.9 ± 8.1%) vs 62.9 ± 6.0%, P = .03).

Conclusion: The majority of fistula in this study originated from the RCA and terminated in the right atrium or the right ventricle. Transcatheter and surgical closure are both relatively safe and effective, with the potential for shortened length of hospital stay following transcatheter closure.

KEYWORDS

coronary artery fistula, clinical, echocardiographic and angiographic characteristics, surgical closure, transcatheter closure

1 | INTRODUCTION

Coronary artery fistula (CAF) is a rare anomaly of the cardiovascular system, defined as an abnormal connection between a coronary

Huynh and Truong contributed equally to this manuscript.

artery and a cardiac chamber or vessel. CAFs are observed in 0.002% of the general population¹ and account for 0.2%-0.4% of all congenital heart disease cases.^{2,3} The most common symptoms and complications of CAF include dyspnea, myocardial ischemia, arrhythmia, congestive heart failure, pulmonary hypertension, infective endocarditis, and aneurysm rupture.^{4,5} Surgical or transcatheter

intervention is recommended in patients who have symptoms, unexplained ventricular systolic or diastolic dysfunction or enlargement, or a large fistula regardless of symptomatology.⁶ We report the demographic, clinical, echocardiographic, and angiographic characteristics of CAF in patients encountered over a 24-year period and compare the short-term outcomes between surgical and transcatheter closures.

2 | MATERIALS AND METHODS

2.1 | Study design

This study was performed at The Heart Institute and Tam Duc Hospital of Cardiology, which are tertiary care referral hospitals located in Ho Chi Minh City, South Vietnam. The hospital charts of patients admitted with the diagnosis of a coronary artery fistula between January 1992 and April 2016 were retrospectively reviewed. Two-dimensional echocardiography was performed in the parasternal short-axis view of the aorta to visualize the diameter of the left and right coronary arteries. Color Doppler was performed from the parasternal, apical, and subcostal views to identify the high-velocity flow from the coronary artery through its fistulous connection into the cardiac chamber or vessel. A total of 119 consecutive patients with diagnosis of definite CAF were eligible for inclusion. This study was approved by the institutional review boards (IRB) of the two participating hospitals. Informed consent was waived because of the retrospective nature of the study.

2.2 | Statistical analysis

Continuous variables are expressed as mean ± standard deviation (SD) for normal distributions and median + interquartile range for nonnormal distributions. Categorical variables were represented as frequencies and percentages. For the evaluation of qualitative variables, we used the Chi-Square test. To test for significant differences between continuous variables in two groups, independent sample t-tests were performed. Statistical analysis was performed using the SPSS 22 software program (SPSS Inc., Chicago, IL, USA). A *P* value of <.05 was considered statistically significant.

3 | RESULT

3.1 | Baseline characteristics

Baseline characteristics and clinical findings on admission for the 119 CAFs cases were shown in Table 1. The median age of patients was 15 years (range, 1-79 years), with 49 male (41%) and 70 female (59%). There were 77 patients (64.7%) who presented with symptoms, and 91 (76.5%) who presented with a murmur, most commonly being a prominent continuous murmur. Interestingly, a murmur was not apparent in up to 24% patients (Table 1). Pulmonary hypertension, severe heart failure, valve regurgitation, and atrial flutter or fibrillation were the most common Congenital Heart Disease

TABLE 1 Characteristics of study sample

Clinical characteristics	n = 119
Age	15 (1-79)
Female	70 (58.8)
Symptom	
Asymptomatic	42 (35.3)
Chest pain	22 (18.5)
NYHA I-II	32 (26.9)
NYHA III-IV	13 (10.9)
Others ^a	10 (8.4)
Murmur	
No	28 (23.5)
Continuous murmur	56 (47.1)
Systolic murmur	31 (26.1)
Diastolic murmur	4 (3.4)
ECG	
Sinus rhythm	65 (54.6)
Atrial flutter/fibrillation	13 (10.9)
Other abnormality ^b	41 (34.5)
Chest X-ray	
Normal	43 (36.1)
Abnormal	76 (63.9)
Cardiac enlargement	43 (36.1)
Cardiac enlargement and increased pulmonary vasculature	33 (27.7)

Note: Continuous variables are expressed as median and interquartile range. Categorical variables are presented as *n* (%). ^aPalpitation, presyncope, tachyarrhythmia, infective endocarditis. ^bRight ventricular hypertrophy, left ventricular hypertrophy, right bundle branch block, T wave inversion > 2 leads, ST segment depression > 0.5 mm at least 2 leads, premature atrial or ventricular complex.

complications (Table 2). Most patients with symptoms, complications, or electrocardiographic abnormalities were 20 years of age and older, while a continuous murmur was most frequent in those less than 20 years of age (Table 3).

3.1.1 | Electrocardiogram and chest X-ray

The electrocardiogram was normal in 54.6%. Left or right ventricular hypertrophy, right bundle branch block, T wave inversion, and ST segment depression were present in 34.5% of all cases, while atrial flutter or fibrillation accounted for 10.9% (Table 1). Evidence of cardiac enlargement or increased pulmonary vasculature was seen in 76 patients (63.9%) on chest X-ray (Table 1).

3.1.2 | Imaging

Transthoracic echocardiography was performed in all patients. The sensitivity of echocardiography for CAF diagnosis was up to 79% (Table 4). The mean dimension of the coronary artery origin was

TABLE 2 Complication of coronary artery fistula in the study sample

Complication	n = 119
Severe HF, NYHA III-IV	13 (10.9)
Atrial flutter/fibrillation	13 (10.9)
Significant valvar regurgitation	14 (11.8)
Endocarditis	3 (2.5)
Coronary aneurysm	11 (9.2)
Rupture of coronary aneurysm	1 (0.8)
Thrombus in coronary aneurysm	3 (2.5)
Death	1 (0.8)
Pulmonary hypertension	36 (30.3)

Note: Categorical variables are presented as n (%).

Abbreviations: HF, heart failure; NYHA, New York Heart Association.

11.6 ± 4.9 mm with a left ventricular ejection fraction of 65 ± 7%. Patients above 20 years of age had a large dimension of the coronary artery origin compared to those aged 20 or under, although not statistically significant (12.8 ± 5.3 mm vs 11.00 ± 4.67 mm, P = .244). Thirty-one patients (25%) underwent multidetector computed tomography (MDCT) and 57 patients (48%) underwent coronary angiography. The entry and exit points of CAF varied with the right coronary artery (RCA) involved in 64 patients (54%) and the

TABLE 3 Comparison in two age subgroups

	Age < 20 (n = 65)	Age > 20	- Р
Male	30 (46.2)	19 (35.2)	.31
Symptomatic	25 (38.5)	52 (96.3)	<.001
Murmur	55 (84.6)	35 (64.8)	.08
ECG abnormality	25 (38.5)	29 (53.7)	<.001
CXR abnormality	46 (70.8)	30 (55.6)	.04

Note: Categorical variables are presented as n (%).

TABLE 4Echocardiographic characteristics in 119 patients withCAF

Sensitivity	94 (79%)
Dimension of the coronary artery origin (mm)	11.6 ± 4.9
Coronary artery/aorta ratio	0.58 ± 0.21
LVEF (%)	65 ± 7
Mean PAP (mm Hg)	33.5 ± 9.1
Proportion of pulmonary hypertension	36 (30.3)
Abnormal wall motion	7 (5.9%)
Cardiac enlargement	89 (74.8%)

Notes: Continuous variables are expressed as mean \pm standard deviation. Categorical variables are presented as n (%).

Abbreviations: LVEF, left ventricular ejection fraction; PAP, pulmonary artery pressure.

left coronary artery involved in 48 patients (40%). Seven patients (6%) had involvement of both coronary arteries. The most common fistula position was the right atrium (34.5%) or right ventricle (31.1%), mostly commonly involving a single fistula (Tables 5 and 6, Figure 1). Thirteen patients (10.9%) had two or more fistulas and 9% of patients were associated with other forms of congenital heart disease, including atrial septal defect, ventricular septal defect, or a patent arterial duct (Table 5).

3.1.3 | Treatment

Conservative medical management was elected in 22 patients (18.5%). Eighty-six patients (72.3%) underwent surgical closure and 11 patients (9.2%) had transcatheter closure (Table 7). In comparison with surgery, hospital length of stay was shorter in patients following transcatheter closure. Although postprocedural left ventricular ejection fraction was better in patients following transcatheter closure, both groups had a normal average postprocedural value (Table 8). There was one death in the surgery group due to aneurysmal rupture.

TABLE 5 Characteristics of coronary artery fistula in the study

Characteristics	n = 119
Coronary artery fistula	
Right coronary artery	64 (53.8)
Left coronary artery	48 (40.3)
LM, LAD	37 (31.1)
LCx	11 (9.2)
Both right and left coronary artery	7 (5.9)
Fistula position	
Right atria	41 (34.5)
Right ventricle	37 (31.1)
Left atria	3 (2.5)
Left ventricle	15 (12.6)
Pulmonary trunk	20 (16.8)
Coronary sinus	3 (2.5)
Number of fistula	
1 hole	106 (89.1)
≥2 holes	13 (10.9)
Other heart defects	
Other congenital heart disease ^a	11 (9.2)
Valvular heart disease, coronary stenosis	13 (10.9)
Coronary aneurysm	11 (9.2)
Thrombus in coronary aneurysm	3 (2.5)
Endocarditis	3 (2.5)

Note: Categorical variables are presented as n (%).

Abbreviations: LAD, left anterior descending; LCx, left circumflex; LM, left main.

^aAtrial septal defect, ventricular septal defect and patent ductus arteriosus.

TABLE 6Positional characteristics of coronary artery fistula inthe study

	Right coronay artery (n = 62)	Left coro- nary artery (n = 50)	Left and right coronary artery (n = 7)
Right atria	22 (35.5)	19 (38)	0 (0)
Right ventricle	30 (48.4)	7 (14)	0 (0)
Left atria	0 (0)	2 (4)	1 (14.3)
Left ventricle	8 (12.9)	7 (14)	0 (0)
Pulmonary trunk	1 (1.6)	13 (26)	6 (85.7)
Coronary sinus	1 (1.6)	2 (4)	O (O)

Note: Categorical variables are presented as n (%).

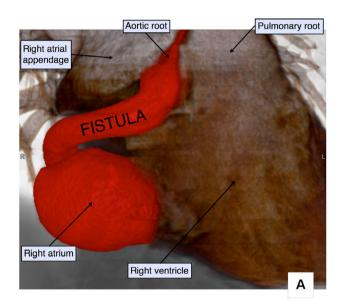

FIGURE 1 This 3D endocast computed tomography reconstruction demonstrates the most common coronary arterial fistula, communicating from the proximal right coronary artery to the right atrium. The aortic root, fistulous connection, and right atrium are highlighted in red. The portion of the right atrium between the right atrial appendage and the distal right atrium opacified from the fistulous connection is poorly visualized due to the differences in opacification

4 | DISCUSSION

Approximately two-thirds of patients presenting with CAF were symptomatic at presentation, although most patients under 20 years of age were generally asymptomatic. Furthermore, dyspnea was more common in the younger cohort, while chest pain presented more commonly in the older cohort. This is consistent with the CAF cohort reported by Liberthson et al.⁷ In their study of 13 new and review of 174 previously reported patients, only 19% of those under 20 years of age had preoperative symptoms, in contrast to 63% of those aged 20 years or over. In the reports by Song et al and Lo et al of pediatric-aged patients, 84% and 74% patients had no symptoms,

Congenital Heart Disease

WILEY

TABLE 7 Characteristics of treatment in the study sample

	n = 119
Treatment method	
Surgery	86 (72.3)
Transcatheter closure	11 (9.2)
Conservative therapy	22 (18.5)
Hospital lengths (days)	12 ± 6.5
Residual fistula	8 (6.7)
In-hospital mortality	1 (0.8)

Notes: Continuous variables are expressed as mean \pm standard deviation. Categorical variables are presented as n (%)

TABLE 8	Comparison	of surgical and	transcatheter	therapy
---------	------------	-----------------	---------------	---------

	Transcatheter inter- vention (n = 11)	Surgery (n = 86)	Р
Hospital length of stay (days)	5.4 ± 3.8	12.6 ± 6.5	.02
Preoperation LVEF (%)	66.5.± 5.9	65.5 ± 6.7	.65
Postoperation LVEF (%)	67.9 ± 8.1	62.9 ± 6.0	.03
Postoperation PAP (mm Hg)	26.4 ± 4.2	27.3 ± 5.5	.69
Residual fistula (%)	2 (18.2)	6 (7.0)	.42
Unsuccessful technique (%)	1 (9.1)	1 (1.2)	.49
Complication ^a (%)	1 (9.1)	6 (7.0)	.72
In-hospital mor- taliy (%)	0 (0)	1 (1.2)	.73
Reintervention (%)	1 (9.1)	4 (4.6)	.46

Notes: Continuous variables are expressed as mean \pm standard deviation. Categorical variables are presented as n (%).

Abbreviations: LVEF, left ventricular ejection fraction; PAP, pulmonary artery pressure.

^aVentricular arrhythmia, infection, pericardium effusion, coronary artery rupture, myocardial infarction.

respectively.^{8,9} On the other hand, in the reports by Albeyoglu et al and Abdelmoneim et al of 21 adult patients, the majority were symptomatic.^{10,11} This is likely explained by the inclusion of older patients.

Similarly, the majority of patients presented with a murmur on examination (continuous murmur in nearly half), which was more common in the younger cohort. Lo et al and Albeyoglu et al both reported similar proportions of patients presenting with a murmur, 77.8% and 85.7%, respectively.^{8,10} Half of their patients presented with electrocardiographic abnormalities and 64% with cardiac enlargement or increased pulmonary vascular on chest X-ray, similar to prior reports and the present series.⁷ Older patients tend to have a larger dimension of the coronary artery in CAF that may in part be explained by the fact that young patients with a large shunt are more likely to undergo intervention at the time of admission. Patients with a small shunt who are asymptomatic will have conservative medical

HUYNH ET AL.

management and follow-up. The fistulas may increase in size over time, although this does not occur invariably and the fistula pattern might affect the fistula size since larger shunts occur with CAF to the right side rather than the left side of the heart.^{6,12}

In our study, the source of the fistula was most often from the RCA with the left main coronary artery and its branches being much less involved. The most common fistula pattern was from RCA to right ventricle or right atrium, consistent with prior studies.¹³⁻¹⁵ However, other studies have suggested that the majority of fistulas originate from the left main coronary artery or its branches and terminate in the right atrium, right ventricle or pulmonary trunk.^{10,16} These differences may be related to a smaller sample size or differences between varying ethnic populations.

Our study observed comparable rates of successful fistula closure between transcatheter and surgical procedures, although the residual fistula rate appeared higher (difference not statistically different) in the transcatheter group. Both closure strategies had a low rate of postprocedure complications and mortality. Not surprisingly, transcatheter closure had a shorter hospital length of stay and was associated with better postoperative left ventricular ejection fraction when compared to surgical closure. Transcatheter closure of CAF has become a feasible and effective alternative therapy to surgical closure with good outcome in previously published studies,¹⁷⁻¹⁹ with good long-term results.^{13,15,20} Although we did not assess long-term outcomes, our study supports the relative efficacy and short-term safety of both transcatheter and surgical closure.

4.1 | Limitations

This is a retrospective study of a relatively small sample size, and does not evaluate the natural history or long-term treatment results. However, our aim was to better characterize the phenomenon in the Southeast Asian population. This study is also limited in that the data were collected from patients seen at two tertiary care hospitals in South Vietnam which are large referral centers for congenital heart disease, and may not be representative of other populations. However given the low prevalence of the condition, a focused patient stream was necessary to study a meaningful number of patients.

4.2 | Conclusion

CAF is a relatively rare coronary congenital anomaly, with patients commonly coming to clinical attention following auscultation of a murmur or presenting with symptoms. The majority of fistula in this study originated from the right coronary artery and terminated in the right atrium or the right ventricle. Transcatheter and surgical closures are both relatively safe and effective, with the potential for shortened length of hospital stay following transcatheter closure.

CONFLICT OF INTEREST

The authors declare that they have no conflicts of interest with the contents of this article.

AUTHOR CONTRIBUTIONS

Concept/design: Huynh, Truong

Data analysis/interpretation: Huynh, Truong, Ngo, Chung

Drafting article: Huynh, Truong, Ngo, Mazur, Tretter, Kereiakes, Le, Pham

Critical revision of article: Huynh, Truong, Mazur, Tretter, Kereiakes, Le, Pham

Approval of article: Huynh, Truong, Ngo, Dang, Mazur, Chung, Tretter, Kereiakes, Le, Pham

Statistics: Huynh, Truong, Chung

Data collection: Huynh

ORCID

Kieu T. Huynh 🕩 https://orcid.org/0000-0002-2275-1337

REFERENCES

- 1. Gaynor JW, Jacobs JP, Jacobs ML, et al. Congenital Heart Surgery Nomenclature and Database Project: update and proposed data harvest. Ann Thorac Surg. 2002;73(3):1016-1018.
- Davis JT, Allen HD, Wheller JJ, et al. Coronary artery fistula in the pediatric age group: a 19-year institutional experience. *Ann Thorac Surg.* 1994;58(3):760-763.
- Kardos A, Babai L, Rudas L, et al. Epidemiology of congenital coronary artery anomalies: a coronary arteriography study on a central European population. *Cathet Cardiovasc Diagn*. 1997;42(3):270-275.
- 4. Gowda RM, Vasavada BC, Khan IA. Coronary artery fistulas: clinical and therapeutic considerations. *Int J Cardiol*. 2006;107(1):7-10.
- Shyam Sunder KR, Balakrishnan KG, Tharakan JA, et al. Coronary artery fistula in children and adults: a review of 25 cases with longterm observations. *Int J Cardiol.* 1997;58(1):47-53.
- 6. Warnes CA, Williams RG, Bashore TM, et al. ACC/AHA 2008 guidelines for the management of adults with congenital heart disease: a report of the American College of Cardiology/American Heart Association Task Force on Practice Guidelines (Writing Committee to Develop Guidelines on the Management of Adults With Congenital Heart Disease). Developed in Collaboration With the American Society of Echocardiography, Heart Rhythm Society, International Society for Adult Congenital Heart Disease, Society for Cardiovascular Angiography and Interventions, and Society of Thoracic Surgeons. J Am Coll Cardiol. 2008;52(23):e143-e263.
- Liberthson RR, Sagar K, Berkoben JP, Weintraub RM, Levine FH. Congenital coronary arteriovenous fistula. Report of 13 patients, review of the literature and delineation of management. *Circulation*. 1979;59(5):849-854.
- Lo M-H, Lin I-C, Hsieh K-S, et al. Mid- to long-term follow-up of pediatric patients with coronary artery fistula. J Formos Med Assoc. 2016;115(7):571-576.
- Song G, Zhang J, Ren W, Li Y, Zhou K. Pediatric coronary artery fistula: echocardiographic case reports and literature review of treatment strategy. *SpringerPlus*. 2016;5(1):1583.
- Albeyoglu S, Aldag M, Ciloglu U, et al. Coronary arteriovenous fistulas in adult patients: surgical management and outcomes. Braz J Cardiovasc Surg. 2017;32:15-21.
- Abdelmoneim SS, Mookadam F, Moustafa S, et al. Coronary artery fistula: single-center experience spanning 17 years. J Interv Cardiol. 2007;20(4):265-274.
- 12. Qureshi SA. Coronary arterial fistulas. Orphanet J Rare Dis. 2006;1:51.

👬 Conge<u>nital Heart Dise</u>ase

- 13. Lowe JE, Oldham HN Jr, Sabiston DC Jr. Surgical management of congenital coronary artery fistulas. *Ann Surg.* 1981;194(4):373-380.
- Dodge-Khatami A, Mavroudis C, Backer CL. Congenital Heart Surgery Nomenclature and Database Project: anomalies of the coronary arteries. Ann Thorac Surg. 2000;69(4 suppl):S270-S297.
- Yim D, Yong MS, d'Udekem Y, Brizard CP, Konstantinov IE. Early surgical repair of the coronary artery fistulae in children: 30 years of experience. Ann Thorac Surg. 2015;100(1):188-194.
- Canga Y, Serhan Ozcan K, Emre A, et al. Coronary artery fistula: review of 54 cases from single center experience. *Cardiol J.* 2012;19(3):278-286.
- 17. Jama A, Barsoum M, Bjarnason H, Holmes DR, Rihal CS. Percutaneous closure of congenital coronary artery fistulae: results and angiographic follow-up. *JACC Cardiovasc Interv.* 2011;4(7):814-821.
- Zhu X-Y, Zhang D-Z, Han X-M, et al. Transcatheter closure of congenital coronary artery fistulae: immediate and long-term follow-up results. *Clin Cardiol*. 2009;32(9):506-512.

- Armsby LR, Keane JF, Sherwood MC, Forbess JM, Perry SB, Lock JE. Management of coronary artery fistulae. Patient selection and results of transcatheter closure. J Am Coll Cardiol. 2002;39(6):1026-1032.
- 20. Kamiya H, Yasuda T, Nagamine H, et al. Surgical treatment of congenital coronary artery fistulas: 27 years' experience and a review of the literature. *J Card Surg.* 2002;17(2):173-177.

How to cite this article: Huynh KT, Truong VT, Ngo TNM, et al. The clinical characteristics of coronary artery fistula anomalies in children and adults: A 24-year experience. *Congenital Heart Disease*. 2019;14:772–777. <u>https://doi.</u> org/10.1111/chd.12781